ORIGINAL ARTICLE



Late relapse of chronic myeloid leukemia after allogeneic bone marrow transplantation points to KANSARL (KANSL1::ARL17A) alteration: a case report with insights on the molecular landscape

Diletta Fontana¹ · Giovanni Paolo Maria Zambrotta^{1,2} · Antonio Scannella¹ · Rocco Piazza^{1,2} · Carlo Gambacorti-Passerini^{1,2}

Received: 29 August 2023 / Accepted: 31 January 2024 © The Author(s) 2024

Abstract

Chronic myeloid leukemia is a myeloproliferative neoplasm characterized by the presence of the Philadelphia chromosome and the consequent BCR::ABL1 oncoprotein. In the era before the introduction of tyrosine kinase inhibitors (TKIs), the only potentially curative treatment was allogeneic hematopoietic stem cell transplantation (HSCT). Here, we present the case of a patient affected by CML who experienced a relapse 20 years after allogeneic HSCT. Following relapse, the patient was treated with imatinib and bosutinib, resulting in a deep molecular response and successfully discontinued treatment. Additional analysis including whole-exome sequencing and RNA sequencing provided some insights on the molecular mechanisms of the relapse: the identification of the fusion transcript *KANSL1::ARL17A (KANSARL)*, a cancer predisposition fusion gene, could justify a condition of genomic instability which may be associated with the onset and/or probably the late relapse of his CML.

Keywords CML · Next-generation sequencing · Late relapse · KANSARL · BCR::ABL1

Introduction

Allogeneic hematopoietic stem cell transplantation (HSCT) represented the only potentially curative therapy for chronic myeloid leukemia (CML) until 2000. Its application to CML patients showed a continuous decrease since the introduction of tyrosine kinase inhibitors (TKIs), which have transformed CML from a once fatal to a manageable disease for the vast majority of patients [1]. Indeed, in the pre-TKI era, allogeneic HSCT was the standard first-line therapy for CML patients, while now [2], it is reserved

Diletta Fontana and Giovanni Paolo Maria Zambrotta contributed equally to this work.

Diletta Fontana diletta.fontana@unimib.it

- ¹ Department of Medicine and Surgery, University of Milano-Bicocca, via Cadore 48, Monza, MB 20900, Italy
- ² Hematology Division and Bone Marrow Unit, IRCCS, San Gerardo dei Tintori, Monza, Italy

for patients who do not achieve a sustained cytogenetic remission or have progressive disease [3–6]. Large number of patients have undergone allogeneic HSCT since the early 1980s, and although most of the risk of death occurs within the first 2 years after transplantation, patients have an increased risk of mortality compared to the general population for at least 10 years post-transplant [7, 8]. The increased mortality is related to complications of chronic graft versus host disease (GVHD), infectious, second malignancies, organ dysfunction, and in some cases, relapse [9]. Usually, relapse after allogeneic HSCT occurs within the first years after transplant, but later relapses have also been described [9–12].

Here, we present the case of an Italian CML patient with Caucasian ethnicity, who experienced a relapse 20 years after allogeneic HSCT, performed in first chronic phase (CP). NGS analysis, including whole-exome sequencing (WES) performed on both the diagnosis and the relapse samples, and RNA sequencing of diagnosis sample, offer an intriguing insight into the pathogenesis of his relapse.

Case presentation

The patient was a previously healthy 36-year-old man, who had been diagnosed with CML in CP in November 1996. Cytogenetics revealed 46,XY,t(9;22)(q34;q11) in 20 out of 20 metaphases. After treatment with hydroxyurea and interferon, in January 1997, he achieved complete hematological remission and he underwent allogeneic HSCT from a human leukocyte antigen (HLA)-identical sibling donor (sister). Conditioning regimen consisted in cyclophosphamide and total body irradiation (TBI), which caused hypothyroidism and sterility. Post-transplant follow-up was always negative for disease recurrence, and in 2001, it was interrupted due to the patient's request.

In October 2016, he was admitted with symptoms of dyspnea, fatigue, dizziness, and weight loss. The peripheral blood examination revealed a severe anemia (Hb 79 g/L), a platelet count of 81×10^9 /L and a white blood cell (WBC) count of 3.8×10^{9} /L, with 1.7×10^{9} /L neutrophils (44.7%), 0.02×10^9 /L basophils (0.5%), some immature myeloid cells (1.8% myelocytes), 0.9% blasts and some pseudo-Pelger elements, thus fulfilling criteria for an accelerate phase CML. The physical exam was normal. Bone marrow (BM) aspiration and biopsy revealed a hypercellular marrow at 90% with myeloid hyperplasia and a shift toward immaturity, increased atypical megakaryocytes, and increased blasts (12%). Cytogenetics revealed 46,XX in 1 of 20 metaphases and 46,XY, +8,t(9;22)(q34;q11),-17,der(18)t(17;18) (q11;p11) or -18,der(17),t(17;18)(p11;q11) in the remaining 19 metaphases. The presence of the BCR::ABL1 transcript was confirmed by reverse transcriptase polymerase chain reaction (RT-PCR). In November 2016, imatinib treatment was started at a dose of 600 mg daily. After 6 months (in May 2017), the patient achieved a complete cytogenetic response (CCyR), with standard cytogenetic demonstrating 46,XX in all 20 metaphases, and a BCR::ABL1/ABL1 RT-PCR ratio of 0.016% IS (International Scale), corresponding to a major molecular response (MMR, or MR3 = %IS ≤ 0.1). At 9 months (in August 2017), he achieved a deep molecular response (DMR) of MR5 (%IS≤0.001). Subsequently, owing to intolerance to imatinib (particularly because of anemiarelated symptoms, as well as lower limbs arthromyalgia and muscle cramps), the drug was firstly reduced to 400 mg daily for a brief period and then, in February 2018, the treatment was switched to bosutinib, at a starting dose of 300 mg daily, then lowered to 200 mg. The patient kept maintaining an optimal molecular response on subsequent monitoring, with an undetectable transcript level (MR5 = %IS ≤ 0.001) on RT-PCR since July 2018. Similar to imatinib, treatment with bosutinib was not well tolerated, owing to severe asthenia and lower limbs arthralgias. Therefore, TKI treatment was discontinued at patient's request in October 2019, after 26 months of stable DMR, 14 months of stably undetectable transcript levels, and after 35 months of total TKI treatment duration. In March 2020, 5 months after bosutinib discontinuation, the RT-PCR analysis turned positive (*BCR::ABL1/ABL1* RT-PCR ratio of 0.004% IS; corresponding to MR4 = %IS \leq 0.01), but the patient never lost MMR, with subsequent assessments ranging between MR3 and MR4 until the most recent follow-up, 43 months later (on May 2023).

Materials and methods

Patient's samples

The patient provided written informed consent; this study was conducted in accordance with the Declaration of Helsinki. BM samples were collected at diagnosis and relapse, and leukemic cells were obtained by separation on a Ficoll-Paque Plus gradient (GE Healthcare). Surface markers were evaluated by fluorescence-activated cell sorting (FACS) analysis, and myeloid cells (positive for CD33, CD13, or CD117 staining) made up > 80% of the total cells.

Whole-exome sequencing

WES was performed on paired bone marrow samples obtained at diagnosis and at relapse. Genomic DNA (gDNA) was extracted from 10 million WBC with PureLink Genomic DNA kit (Thermo-Fisher-Scientific) according to manufacturer's instructions. Then, 1 µg of gDNA was used to generate exome libraries (Galseq). The Illumina Nextera® Rapid Capture Exome Kit (Illumina Inc.) was used to enrich the genomic libraries for the exonic regions. WES was performed with a mean coverage of 80X. Image processing and basecall were performed using the Illumina Real Time Analysis Software. Paired Fastq files were aligned to the human reference genome (GRCh38/hg38) using the BWA-MEM algorithm [13]. Duplicates were annotated using Samblaster. Quality of the aligned reads, duplicate removal, somatic variants calling, annotation, and copy number analysis were performed using CEQer2 [14], a graphical tool for copy number alteration (CNA) detection in the context of exome-sequencing experiments. Variants were annotated using ClinVar, dbSNP, ExAC, OncoScore, Polyphen2 HVAR, LRT, MutationTaster, MutationAssessor, FATHMM, PROVEAN, VEST3, CADD, DANN, MetaSVM, MetaLR, Integrated fitCons, GERP++, PhyloP7way Vertebrate, PhyloP20way Mammalian, PhastCons7way Vertebrate, and PhastCons20way Mammalian. Splicing variants were analyzed using SpliceFinder [15].

RNA sequencing

Ten million cells were lysed in TRIzol (Thermo Fisher Scientific) and RNA was extracted according to manufacturer's instructions. Then, 2 μ g of RNA (concentration 400 ng/ μ l) were used for library preparation (Galseq); the average persample read count was 35 M. The library was sequenced on an Illumina HiSeq 2500 with 76 bp paired-end reads. FastQ sequences were aligned to the human genome (GRCh38/ hg38) using Star [16] and processed with Samtools [17]. Bam files were analyzed using CEQer2, an evolution and integration of FusionAnalyser [18] and CEQer [14].

Results

Whole-exome sequencing analysis

Whole-exome sequencing analyses performed on diagnosis and relapse samples showed great matchability and superimposition between them. This evidence has led us to exclude the possibility of a new leukemia, independent of the first, originating from the transplanted cell (sister's female genome), and thus confirming that it is in all respects a relapse.

Changes in copy number alterations/chromosomal alterations between diagnosis and relapse

Our patient showed several changes in the pattern of CNAs from diagnosis to relapse (Fig. 1A). The paired diagnostic/ relapse samples highlighted the presence of chromosome 8 trisomy (Fig. 1B) thus confirming cytogenetic results, isochromosome 17q, with loss of p53 (Fig. 1C), and a further deletion of a small portion of chromosome 18p (Fig. 1D). While + 8 and i(17q) copy number abnormalities are frequently found in CML patients [19] and, according to the WHO 2016 criteria, are "major route" abnormalities that define accelerated phase (AP) if found in *BCR::ABL1*⁺ cells at diagnosis [20], del(18p) is rarely detected.

A known cause of CML relapse after HSCT, especially in case of haploidentical transplantation, is loss of heterozygosity of class 1 HLA, located on chromosome 6. This is due to the loss of the immune control effect exerted by donor T lymphocytes on the leukemic cells possibly surviving the conditioning

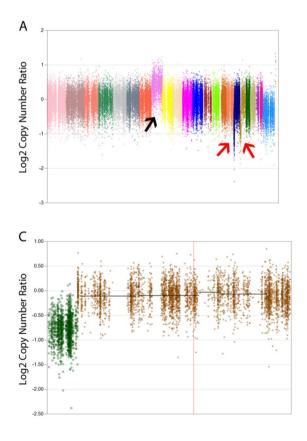

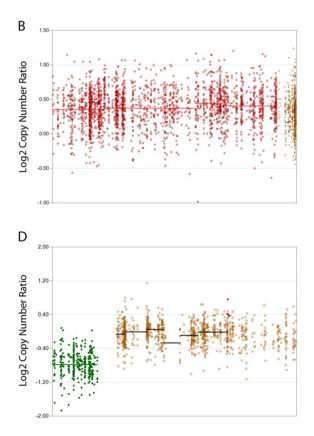

Fig. 1 A Copy number plot (relapse vs. diagnosis). The black arrow points to an amplification of the whole chromosome 8; the red arrows point to deletions occurring in chromosomes 17 and 18. B Individual view of chromosome 8 (relapse vs diagnosis). Thick red horizontal

bar identifies copy gain region. **C** Individual view of chromosome 17 (relapse vs. diagnosis). Thick green horizontal bar identifies copy loss region. **D** Individual view of chromosome 18 (relapse vs. diagnosis). Thick green horizontal bar identifies copy loss region

regimen (the so-called graft versus leukemia (GVL) effect) [21]. Although at time of relapse our patient presented important copy number variations, particularly of genes on chromosome 8, 17, and 18, we did not find copy number variations involving genes on chromosome 6, where genes encoding HLA complex are located (Fig. 2). This fact confirms the known concept that in allografted patients from a highly compatible donor, such as a matched sibling donor (MSD)—like the one of our patient—or a matched unrelated donor (MUD), post-transplant relapse is rarely attributable to loss of heterozygosity of class 1 HLA [21].

Somatic mutations present at relapse

WES analysis of matched diagnosis and relapse samples revealed the presence of mutations occurring on ZNF81 (ChrX:47916366–47916367; G>A; p.R574I; variant allele frequency (VAF) 44.23), CTSC (Chr11:88294204-88294205; T > C; p.N398S; VAF 41.82), and ZGLP1 (Chr19:10305443–10305444; G>A; p.P215L; VAF 36.51) genes (Table 1). ZNF81 is a member of the zinc finger gene family and encodes a protein that likely functions as a transcription factor, and germline mutations in this gene cause an X-linked form of intellectual disability (MRX45). CTSC encodes a member of the peptidase C1 family and lysosomal cysteine proteinase that appears to be a central coordinator for activation of many serine proteinases in cells of the immune system. Defects in the encoded protein have been shown to be a cause of the autosomal recessive disorder Papillon-Lefevre syndrome. ZGLP1 encodes a transcriptional regulator that plays a key role in germ cell development. However, as further explained in the discussion section, none of these mutated genes show a potential role in oncogenesis.

Fusion genes

RNA sequencing analysis performed on the diagnosis sample showed the presence of two fusion genes: *BCR::ABL1* and *KANSL1::ARL17A* (*KANSARL*) (Fig. 3 and Table 2). *BCR::ABL1* is the pathognomonic fusion gene found in CML, while *KANSL1::ARL17A* is a chimeric gene resulted from the fusion between the *KANSL1* and *ARL17A* genes [22]. Unfortunately, we were not able to perform the same analysis on the relapse sample, due to bad quality of sample.

Discussion

CML relapses after allogeneic HSCT performed in CP occur after a median time of 9–15 months, even though a precise cut-off time to define a relapse as "late" does not exist [23, 24]. Few cases of CML relapses occurring many years after HSCT are described, and, to our knowledge, only 3 are documented at or after 20 years (precisely 20, 24, and 25 years). However, in none of these reports, the possible cause of leukemia recurrence has been investigated [9, 11, 25]. This fact may be due to the unavailability of the sample at diagnosis, which must have been kept in very good condition of viability for many years.

The patient presented in this report underwent allogeneic HSCT before the introduction of TKI and his CML relapsed many years later. A comparison of WES between relapse and diagnoses revealed a small number of somatic mutations appearing at relapse, involving 3 genes: *ZNF81*, *CTSC*, and *ZGLP1*. Using the OncoScore instrument [26], a novel, Internet-based tool to assess the oncogenic potential of genes, it is unlikely that these 3 somatic mutations are

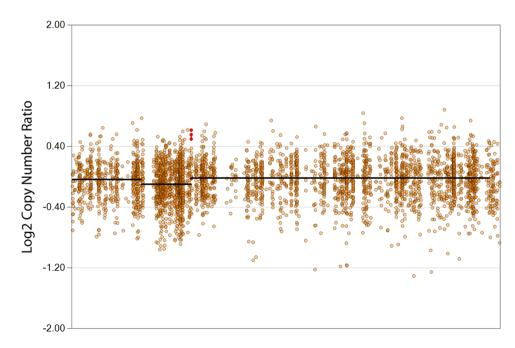

Fig. 2 Individual view of chromosome 6 (relapse vs. diagnosis). No copy number alterations in genes encoding HLA complex are found

Annals of Hematology	Annal	ls of	Hem	atol	ogy
----------------------	-------	-------	-----	------	-----

		יז זטמוום מו זר	mboo mo moon)					
Chromosome Position	Position	Reference base	Reference Variant base base	Gene		Variant (codon) Variant (protein) AA change*	AA change*	Mutation type	Mutation type Variant type* Oncoscore	Oncoscor
ChrX	47916369–47916367 G	G	Т	ZNF81	AGA->ATA	R574I	NonSynonymous	SNV	Somatic	5.267
Chr11	88294204-88294205	Т	C	CTSC	AAC->AGC	N398S	NonSynonymous	SNV	Somatic	15.841
Chr19	10305443-10305444	IJ	A	ZGLP1	CCG->CTG	P215L	NonSynonymous	SNV	Somatic	0

involved in the causation of relapse. Indeed, only Oncoscore values of at least 21.09 are considered indicative of a potential role in oncogenesis and none of these 3 mutations has such a value, amounting respectively to 5.267, 15.841, and 0.

The presence of such a little number of somatic mutations is in line with the hypothesis that CML relapses could be determined by a subpopulation of quiescent leukemic stem cells (LSC), which remain silent for many years and, thanks to their slow metabolism, are able to avoid the proapoptotic effect of different therapeutic agents, including traditional chemotherapy and radiotherapy, like the ones used in the patient for the conditioning regimen before transplantation [27]. These LSC show a very limited tendency towards the accumulation of somatic mutations and for this reason the mutational burden of BCR::ABL1-positive cells at the time of relapse can be very similar to that of diagnosis and rarely present drug resistance or tendency to disease progression [28]. In addition, this patient was never exposed to TKI, and therefore, the selective pressure operating during the 20 years post-transplant was aimed at circumventing GVL or other cellular processes, but not kinase inhibitors. This hypothesis is also coherent with the rapid and optimal response to TKI treatment, which let him achieve an MMR 6 months and a DMR 9 months after imatinib initiation.

Another interesting observation is the identification of the fusion transcript KANSL1::ARL17A. This is the first cancer predisposition fusion gene, familiarly inherited, specific to populations of European ancestry origin, identified in 30-52% of the samples from North Americans cancer patients affected by glioblastomas, prostate, breast, lung cancer, and lymphomas. This fusion gene was found, as a germline alteration, in 28.9% of the population of European ancestry origin, differently from the individuals from Asia or Africa, where it is rare or absent [22]. Both ARL1 and KANSL1 genes are located on the reverse strand of the chromosome 17q21.31. KANSL1 encodes an evolutionarily conserved nuclear protein, a subunit of MLL1 and NSL1 complexes that is involved in histone H4 acetylation and p53 Lys120 acetylation [29]. KANSL1 is a microtubule-associated protein that localizes to the spindle poles and in the pericentriolar region during mitosis, contributing to microtubule assembly and stabilization, ensuring faithful chromosome segregation during mitosis. It is also known that knockdown of KANSL proteins leads to marked and terminal mitotic defects, associated with cancer or microdeletion syndrome [30]. ARL17A gene encodes a protein of the ARF family that is involved in multiple regulatory pathways relevant to human carcinogenesis [31]. The fusion peptide encoded by the KANSL1::ARL17A fusion transcript lacks some functional domains, and therefore, cancer patients expressing KANSL1::ARL17A display reduced activities of the histone acetyltransferase KAT8 and p53 [32–34]. Zhou et al. hypothesized that the reduction of these 2 proteins' activities results in hypermutations in certain chromosomal regions of cancer cells and/or epigenetic changes that generate

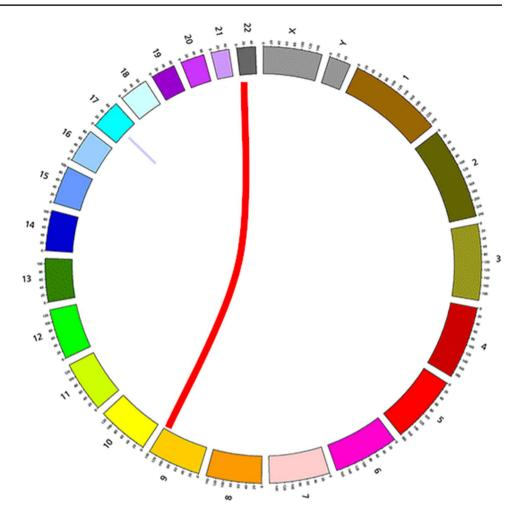

Fig. 3 Fusion genes present at diagnosis. The red line indicates *BCR::ABL1* fusion gene, while the lavender line indicates *KANSL1::ARL17A* fusion gene

Table 2 The fusion genes present at diagnosis are listed. The human genome GRCh38/hg38 was used as reference

Chr1	Chr2	Gene1	Gene2	Position1	Position2	Mutation type	Coverage
Chr17	Chr17	KANSL	ARL17A	46094559-46094701	46352464-46352930	Fusion gene	13
Chr9	Chr22	ABL1	BCR	130713880-130714455	23292540-23292638	Fusion gene	39

new read-through fusion transcripts [22]. Unfortunately, in our case, we were not able to demonstrate if the presence of *KANSL1::ARL17A* fusion gene was present only in somatic cells or also as a germline alteration. Moreover, we were not able to check whether the fusion gene was present in the donor. However, this finding could justify a condition of genomic instability which may be associated with the onset and possibly to the late relapse of his CML. Moreover, to our knowledge, this is the first case documenting the presence of the *KANSL1::ARL17A* fusion gene in a patient affected by CML.

Finally, this case is a rare example of a patient who successfully underwent a TKI discontinuation attempt after a post-HSCT relapse. According to the last US National Comprehensive Cancer Network (NCCN) guidelines, treatment-free remission (TFR) should be attempted in patients who

have been on approved TKI therapy for at least 3 years and who have been in at least MR4 for at least 2 years [35]. Actually, our patient, whose TKI discontinuation was motivated by drug intolerance, stopped bosutinib after 35 months of total TKI treatment duration and after 26 months of stable DMR. Trials on TFR have usually excluded patients who had previously received an allogeneic HSCT. However, the possibility of a successful TKI discontinuation after achieving a new sustained DMR following a relapse occurring many years after transplantation should not be ruled out. Indeed, nowadays, we know that, in another clinical setting, a second successful discontinuation attempt can take place after the failure of a first attempt [36]. A possible biological explanation resides in the progressive exhaustion of quiescent LSC [37, 38]. Making a parallelism with the clinical history of our patient, we could speculate that, if his quiescent LSCs were the reason of his CML relapse almost 20 years after allogeneic HSCT, their eventual exhaustion after the time of a subsequent course of TKI therapy (never received before), leading to a sustained DMR (and even to stable undetectable transcript levels for 14 months before discontinuation) could support a subsequent stable TFR state. Actually, 5 months after bosutinib discontinuation, RT-PCR analysis in our patient turned positive, but he never experienced a molecular relapse (i.e., a loss of MMR) until the last follow-up, 43 months after TKI discontinuation.

These results confirm, as previously published by us and others [39–43], that residual *BCR::ABL1*⁺ cells persist, even after bone marrow transplantation and PCR negativity. Long-term monitoring of the patient is therefore necessary.

In summary, we presented here the case of a CML patient experiencing a relapse 20 years after allogeneic HSCT, emphasizing the need for long-term follow-up for allotransplanted CML patients. Moreover, we provided some insights on the molecular mechanisms of his relapse, with a particular attention to the possible role of a new fusion gene, *KANSL1::ARL17A*, documented for the first time in this disease. Finally, this is a rare example of a successful TKI discontinuation attempt in a CML patient who previously underwent HSCT, had a late relapse, and re-achieved a sustained DMR thanks to TKI treatment.

Author contribution DF: investigation and writing—original draft preparation; GPMZ: resources and writing—original draft preparation; AS: investigation and writing—review and editing; RP: investigation, conceptualization, writing—review and editing, supervision, and funding acquisition; CGP: conceptualization, writing—review and editing, supervision, and funding supervision, and funding acquisition.

Funding Open access funding provided by Università degli Studi di Milano - Bicocca within the CRUI-CARE Agreement. This research was funded by AIRC–Italian Foundation for Cancer Research IG 2018 Id.22082 to R.P. and IG 2017 Id.20112 to C.G-P and the Italian Minister of University MUR Dipartimenti di Eccellenza 2023–2027 (l. 232/2016, art. 1, commi 314–337) to R.P.

Declarations

Competing interests The authors declare no competing interests.

Open Access This article is licensed under a Creative Commons Attribution 4.0 International License, which permits use, sharing, adaptation, distribution and reproduction in any medium or format, as long as you give appropriate credit to the original author(s) and the source, provide a link to the Creative Commons licence, and indicate if changes were made. The images or other third party material in this article are included in the article's Creative Commons licence, unless indicated otherwise in a credit line to the material. If material is not included in the article's Creative Commons licence and your intended use is not permitted by statutory regulation or exceeds the permitted use, you will need to obtain permission directly from the copyright holder. To view a copy of this licence, visit http://creativecommons.org/licenses/by/4.0/.

References

- Druker BJ, Talpaz M, Resta DJ, Peng B, Buchdunger E, Ford JM et al (2001) Efficacy and safety of a specific inhibitor of the BCR-ABL tyrosine kinase in chronic myeloid leukemia. N Engl J Med 344(14):1031–1037. https://doi.org/10.1056/nejm20010405344 1401
- Gale RP, Hehlmann R, Zhang MJ, Hasford J, Goldman JM, Heimpel H et al (1998) Survival with bone marrow transplantation versus hydroxyurea or interferon for chronic myelogenous leukemia. The German CML Study Group Blood 91(5):1810–1819. https://doi.org/10.1182/blood.V91.5.1810
- Giralt SA, Arora M, Goldman JM, Lee SJ, Maziarz RT, McCarthy PL et al (2007) Impact of imatinib therapy on the use of allogeneic haematopoietic progenitor cell transplantation for the treatment of chronic myeloid leukaemia. Br J Haematol 137(5):461–467. https://doi.org/10.1111/j.1365-2141.2007.06582.x
- Lee SJ, Kukreja M, Wang T, Giralt SA, Szer J, Arora M et al (2008) Impact of prior imatinib mesylate on the outcome of hematopoietic cell transplantation for chronic myeloid leukemia. Blood 112(8):3500–3507. https://doi.org/10.1182/ blood-2008-02-141689
- Goldman JM (2007) How I treat chronic myeloid leukemia in the imatinib era. Blood 110(8):2828–2837. https://doi.org/10.1182/ blood-2007-04-038943
- Goldman JM, Majhail NS, Klein JP, Wang Z, Sobocinski KA, Arora M et al (2010) Relapse and late mortality in 5-year survivors of myeloablative allogeneic hematopoietic cell transplantation for chronic myeloid leukemia in first chronic phase. J Clin Oncol 28(11):1888–1895. https://doi.org/10.1200/JCO.2009.26. 7757
- Socié G, Stone JV, Wingard JR, Weisdorf D, Henslee-Downey PJ, Bredeson C et al (1999) Long-term survival and late deaths after allogeneic bone marrow transplantation. Late Effects Working Committee of the International Bone Marrow Transplant Registry. N Engl J Med 341(1):14–21. https://doi.org/10.1056/NEJM1 99907013410103
- Duell T, van Lint MT, Ljungman P, Tichelli A, Socié G, Apperley JF et al (1997) Health and functional status of long-term survivors of bone marrow transplantation. EBMT Working Party on Late Effects and EULEP Study Group on Late Effects. European Group for Blood and Marrow Transplantation. Ann Intern Med 126(3):184–92. https://doi.org/10.7326/0003-4819-126-3-19970 2010-00002
- Sekhri A, Liu D, Rasul M, Ahmed N, Ahmed T, Seiter K (2009) Very late relapse of chronic myelogenous leukemia after allogeneic bone marrow transplantation. Leuk Res 33(9):1291–1293. https://doi.org/10.1016/j.leukres.2009.03.010
- Hirschbuehl K, Rank A, Pfeiffer T, Slawik HR, Schlimok G, Kolb HJ et al (2015) Ponatinib given for advanced leukemia relapse after allo-SCT. Bone Marrow Transplant 50(4):599–600. https:// doi.org/10.1038/bmt.2014.301
- 11. Richards M, Gajewski J (2015) Very late relapse of chronic myelogenous leukemia following stem cell transplant. 1(1):16-7. https://doi.org/10.15406/httj.2015.01.00005
- Yong AS, Goldman JM (1999) Relapse of chronic myeloid leukaemia 14 years after allogeneic bone marrow transplantation. Bone Marrow Transplant 23(8):827–828. https://doi.org/10.1038/ sj.bmt.1701729
- Li H, Durbin R (2009) Fast and accurate short read alignment with Burrows-Wheeler transform. Bioinformatics 25(14):1754–1760. https://doi.org/10.1093/bioinformatics/btp324
- 14. Piazza R, Magistroni V, Pirola A, Redaelli S, Spinelli R, Galbiati M et al (2013) CEQer: a graphical tool for copy number and allelic imbalance detection from whole-exome sequencing data. PLoS

ONE 8(10):e74825. https://doi.org/10.1371/journal.pone.00748 25

- Spinelli R, Pirola A, Redaelli S, Sharma N, Raman H, Valletta S et al (2013) Identification of novel point mutations in splicing sites integrating whole-exome and RNA-seq data in myeloproliferative diseases. Mol Genet Genomic Med 1(4):246–259. https://doi.org/ 10.1002/mgg3.23
- Dobin A, Davis CA, Schlesinger F, Drenkow J, Zaleski C, Jha S et al (2013) STAR: ultrafast universal RNA-seq aligner. Bioinformatics 29(1):15–21. https://doi.org/10.1093/bioinformatics/bts635
- Li H, Handsaker B, Wysoker A, Fennell T, Ruan J, Homer N et al (2009) The sequence alignment/map format and SAMtools. Bioinformatics 25(16):2078–2079. https://doi.org/10.1093/bioinforma tics/btp352
- Piazza R, Pirola A, Spinelli R, Valletta S, Redaelli S, Magistroni V et al (2012) FusionAnalyser: a new graphical, event-driven tool for fusion rearrangements discovery. Nucleic Acids Res 40(16):e123. https://doi.org/10.1093/nar/gks394
- Syed NN, Usman M, Adil S, Khurshid M (2008) Additional chromosomal abnormalities in Philadelphia-positive chronic myeloid leukemia. Hematol Oncol Stem Cell Ther 1(3):166–170. https:// doi.org/10.1016/s1658-3876(08)50025-2
- Arber DA, Orazi A, Hasserjian R, Thiele J, Borowitz MJ, Le Beau MM et al (2016) The 2016 revision to the World Health Organization classification of myeloid neoplasms and acute leukemia. Blood 127(20):2391–2405. https://doi.org/10.1182/blood-2016-03-643544
- Villalobos IB, Takahashi Y, Akatsuka Y, Muramatsu H, Nishio N, Hama A et al (2010) Relapse of leukemia with loss of mismatched HLA resulting from uniparental disomy after haploidentical hematopoietic stem cell transplantation. Blood 115(15):3158–3161. https://doi.org/10.1182/blood-2009-11-254284
- Zhou JX, Yang X, Ning S, Wang L, Wang K, Zhang Y et al (2017) Identification of KANSARL as the first cancer predisposition fusion gene specific to the population of European ancestry origin. Oncotarget 8(31):50594–50607. https://doi.org/10.18632/oncotarget. 16385
- Martínez C, Gomez V, Tomás JF, Parody R, Sureda A, Sanz G et al (2005) Relapse of chronic myeloid leukemia after allogeneic stem cell transplantation: outcome and prognostic factors: the Chronic Myeloid Leukemia Subcommittee of the GETH (Grupo Español de Trasplante Hemopoyético). Bone Marrow Transplant 36(4):301– 306. https://doi.org/10.1038/sj.bmt.1705063
- Kantarjian HM, O'Brien S, Cortes JE, Giralt SA, Rios MB, Shan J et al (2002) Imatinib mesylate therapy for relapse after allogeneic stem cell transplantation for chronic myelogenous leukemia. Blood 100(5):1590–1595. https://doi.org/10.1182/blood.V100.5.1590. h81702001590_1590_1595
- Reikvam H, Skavland J, Gullaksen SE, Hovland R, Gedde-Dahl T, Bruserud Ø et al (2018) Chronic myeloid leukemia relapsing 25 years after allogenic stem cell transplantation. Case Rep Hematol 2018:2045985. https://doi.org/10.1155/2018/2045985
- Piazza R, Ramazzotti D, Spinelli R, Pirola A, De Sano L, Ferrari P et al (2017) Erratum: OncoScore: a novel, Internet-based tool to assess the oncogenic potential of genes. Sci Rep 7:46823. https:// doi.org/10.1038/srep46823
- Holtz MS, Forman SJ, Bhatia R (2005) Nonproliferating CML CD34+ progenitors are resistant to apoptosis induced by a wide range of proapoptotic stimuli. Leukemia 19(6):1034–1041. https:// doi.org/10.1038/sj.leu.2403724
- Holyoake TL, Vetrie D (2017) The chronic myeloid leukemia stem cell: stemming the tide of persistence. Blood 129(12):1595–1606. https://doi.org/10.1182/blood-2016-09-696013
- Li X, Wu L, Corsa CA, Kunkel S, Dou Y (2009) Two mammalian MOF complexes regulate transcription activation by distinct mechanisms. Mol Cell 36(2):290–301. https://doi.org/10.1016/j.molcel. 2009.07.031

- Meunier S, Shvedunova M, Van Nguyen N, Avila L, Vernos I, Akhtar A (2015) An epigenetic regulator emerges as microtubule minus-end binding and stabilizing factor in mitosis. Nat Commun 6:7889. https://doi.org/10.1038/ncomms8889
- Yendamuri S, Trapasso F, Calin GA (2008) ARLTS1 a novel tumor suppressor gene. Cancer Lett 264(1):11–20. https://doi.org/ 10.1016/j.canlet.2008.02.021
- 32. Huang J, Wan B, Wu L, Yang Y, Dou Y, Lei M (2012) Structural insight into the regulation of MOF in the male-specific lethal complex and the non-specific lethal complex. Cell Res 22(6):1078–1081. https://doi.org/10.1038/cr.2012.72
- 33. Fraga MF, Ballestar E, Villar-Garea A, Boix-Chornet M, Espada J, Schotta G et al (2005) Loss of acetylation at Lys16 and trimethylation at Lys20 of histone H4 is a common hallmark of human cancer. Nat Genet 37(4):391–400. https://doi.org/10.1038/ng1531
- Mellert HS, Stanek TJ, Sykes SM, Rauscher FJ, Schultz DC, McMahon SB (2011) Deacetylation of the DNA-binding domain regulates p53-mediated apoptosis. J Biol Chem 286(6):4264–4270. https://doi. org/10.1074/jbc.M110.184663
- Radich JP, Deininger M, Abboud CN, Altman JK, Berman E, Bhatia R et al (2018) Chronic myeloid leukemia, version 1.2019, NCCN clinical practice guidelines in oncology. J Natl Compr Canc Netw 16(9):1108–35. https://doi.org/10.6004/jnccn.2018.0071
- Legros L, Nicolini FE, Etienne G, Rousselot P, Rea D, Giraudier S et al (2017) Second tyrosine kinase inhibitor discontinuation attempt in patients with chronic myeloid leukemia. Cancer 123(22):4403– 4410. https://doi.org/10.1002/cncr.30885
- 37. Malighetti F, Arosio G, Manfroni C, Mauri M, Villa M, Manghisi B et al (2023) DNA damage response (DDR) is associated with treatment-free remission in chronic myeloid leukemia patients. Hemasphere 7(3):e852. https://doi.org/10.1097/HS9.000000000 000852
- Inzoli E, Aroldi A, Piazza R, Gambacorti-Passerini C (2022) Tyrosine kinase inhibitor discontinuation in chronic myeloid leukemia: eligibility criteria and predictors of success. Am J Hematol 97(8):1075–1085. https://doi.org/10.1002/ajh.26556
- Diral E, Mori S, Antolini L, Abruzzese E, Le Coutre P, Martino B et al (2020) Increased tumor burden in patients with chronic myeloid leukemia after 36 months of imatinib discontinuation. Blood 136(19):2237–2240. https://doi.org/10.1182/blood.2019004371
- Devos T, Verhoef G, Steel E, Mazure D, Lewalle P, Bron D et al (2019) Interruption or discontinuation of tyrosine kinase inhibitor treatment in chronic myeloid leukaemia: a Retrospective Cohort Study (SPARKLE) in Belgium. Acta Haematol 142(4):197–207. https://doi.org/10.1159/000499329
- Hernández-Boluda JC, Pereira A, Pastor-Galán I, Alvarez-Larrán A, Savchuk A, Puerta JM et al (2018) Feasibility of treatment discontinuation in chronic myeloid leukemia in clinical practice: results from a nationwide series of 236 patients. Blood Cancer J 8(10):91. https://doi.org/10.1038/s41408-018-0125-0
- Benjamini O, Kantarjian H, Rios MB, Jabbour E, O'Brien S, Jain P et al (2014) Patient-driven discontinuation of tyrosine kinase inhibitors: single institution experience. Leuk Lymphoma 55(12):2879– 2886. https://doi.org/10.3109/10428194.2013.831092
- 43. Thielen N, van der Holt B, Cornelissen JJ, Verhoef GE, Gussinklo T, Biemond BJ et al (2013) Imatinib discontinuation in chronic phase myeloid leukaemia patients in sustained complete molecular response: a randomised trial of the Dutch-Belgian Cooperative Trial for Haemato-Oncology (HOVON). Eur J Cancer 49(15):3242–3246. https://doi.org/10.1016/j.ejca.2013.06.018

Publisher's Note Springer Nature remains neutral with regard to jurisdictional claims in published maps and institutional affiliations.